RedDress

CASE STUDY

- **100% WOUND REDUCTION**
- **TOTAL HEALING IN 5 WEEKS**
- **5 ACTIGRAFT APPLICATIONS**

PATIENT:
47 year-old, female.

PAST MEDICAL HISTORY:
DM2, Hypothyroidism

LABS:
HgB/HCT 11.2/35.7, MCV 77.6, MCH 24.3, Platelets 133

WOUND HISTORY:

- Diabetic Ulcer 2A, Plantar Aspect of Right Foot
- 10 Week Old Ulcer
- ABI Results for the Affected Leg = 1.15
- 1.3 cm2 x 0.4 cm, Moderate Amounts of Serous/ Sanguineous Drainage

PAST TREATMENTS:
Drawtex, Collagen and Regular Surgical Debridement

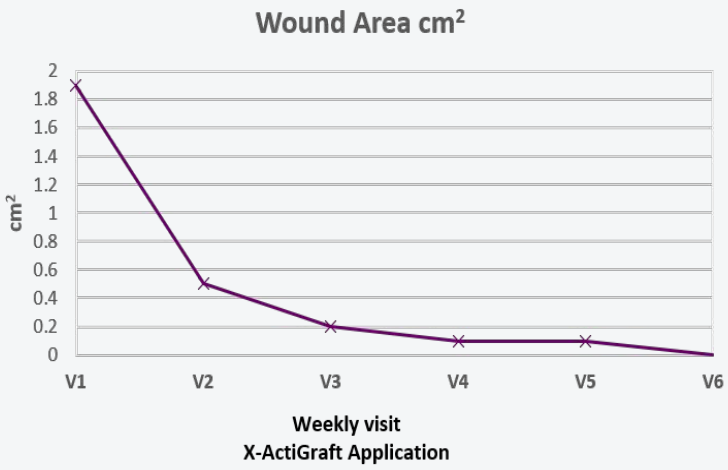

V=Weekly Application

OFFLOADING:
TCC

ACTIGRAFT TREATMENT PROGRESSION:

Day 0

Day 14

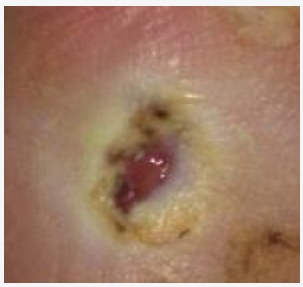

Day 35

RedDress USA
822 A1A North, Ste 310
Ponte Vedra Beach, FL 32082
Tel.: +1.800.674.9615
Fax: +1.800.561.8127